

1/10

FIG. 1A A. Midshaft of femur

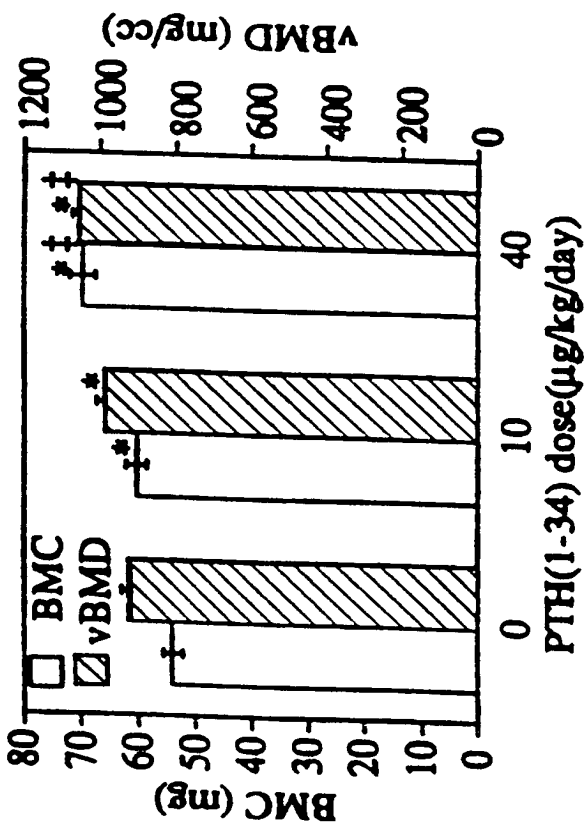

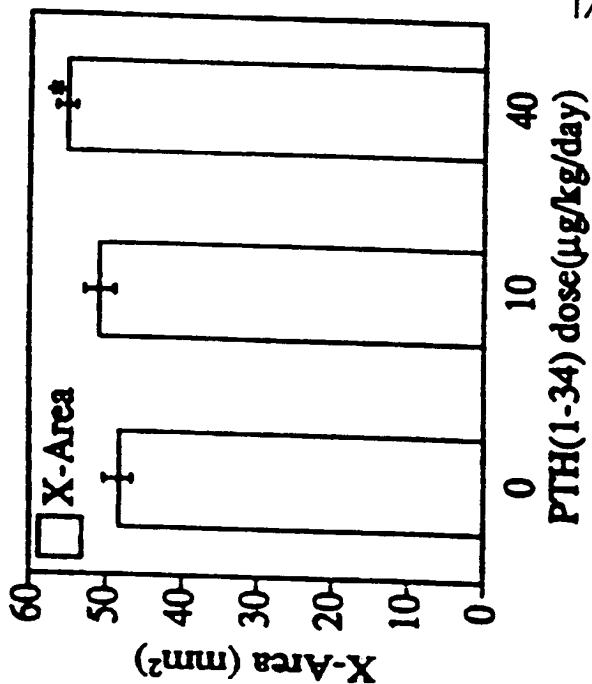

FIG. 1B B. Proximal femur



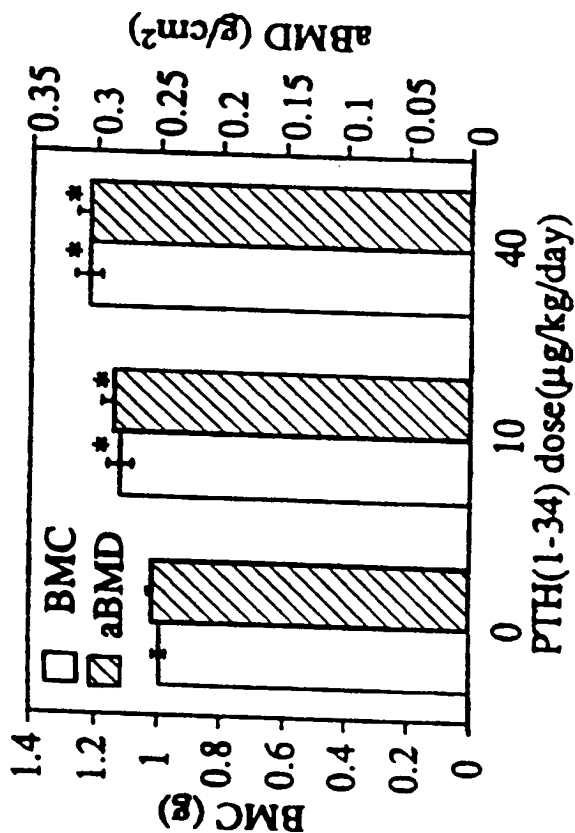

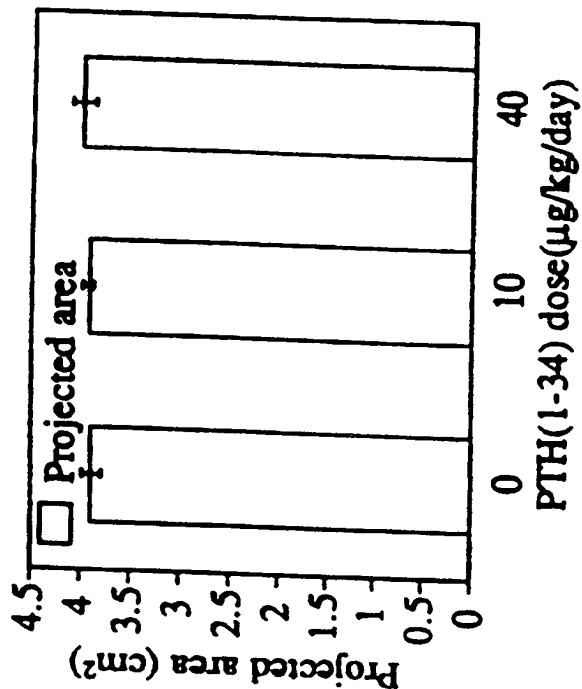

09/647278

FI - 2A

FIG. 2B B



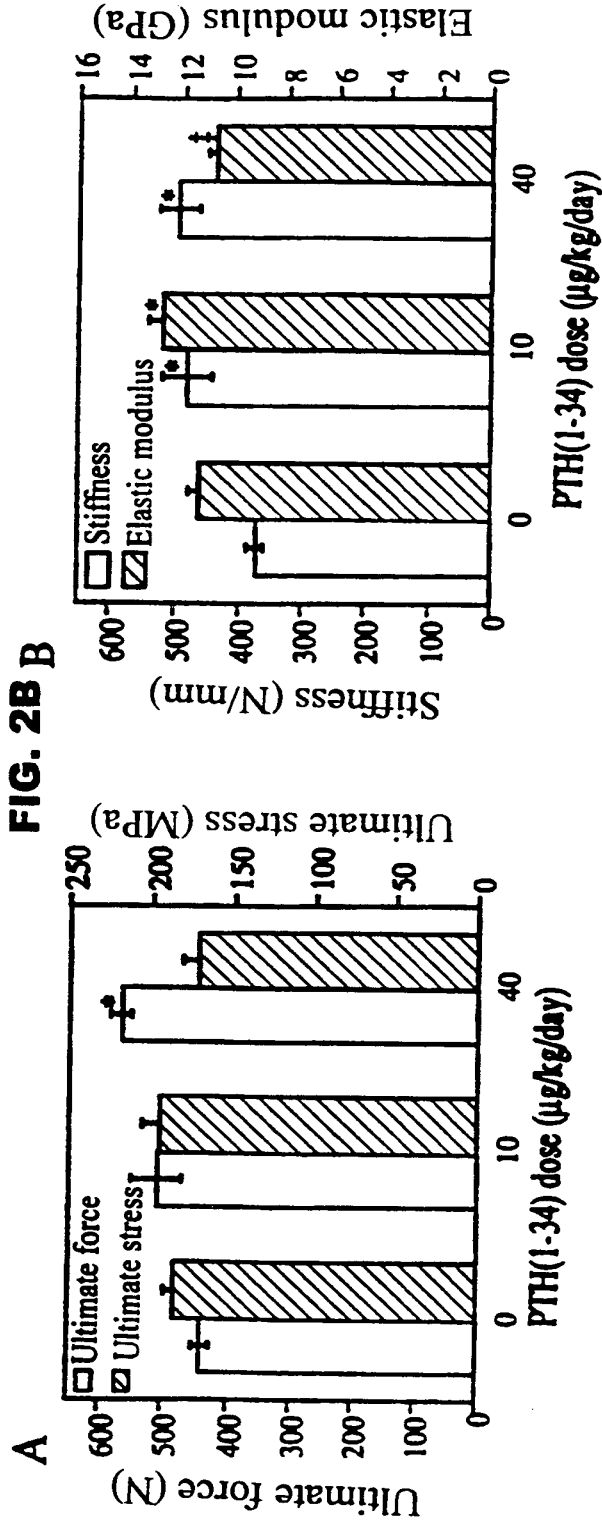

FI - 2C C

FIG. 2D D

FIG. 3

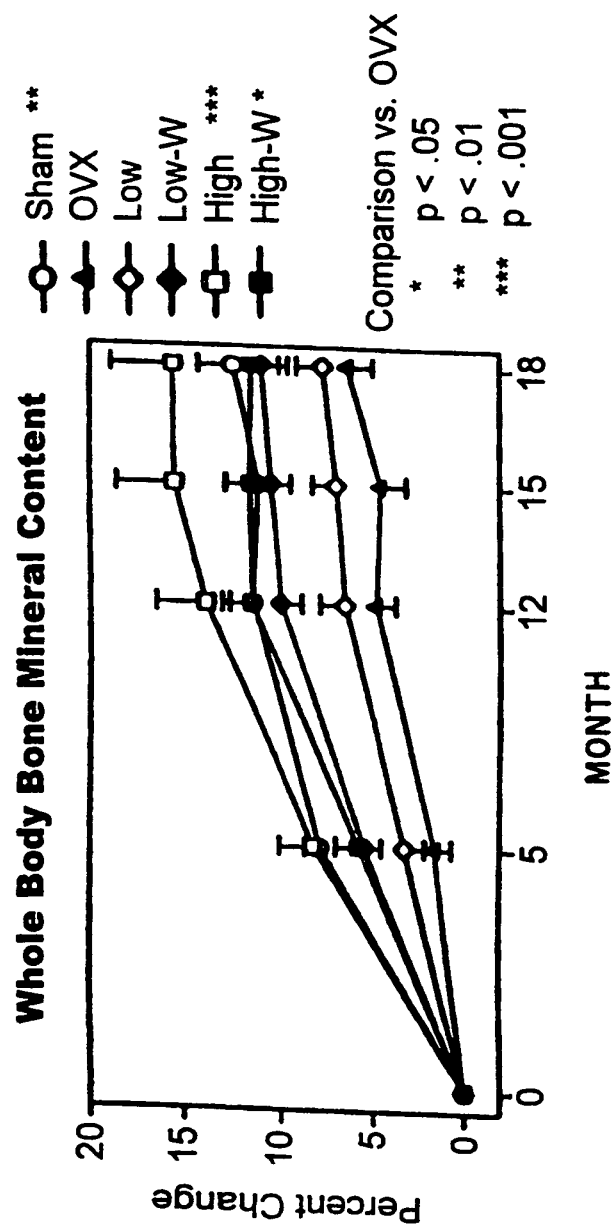

FIG. 4A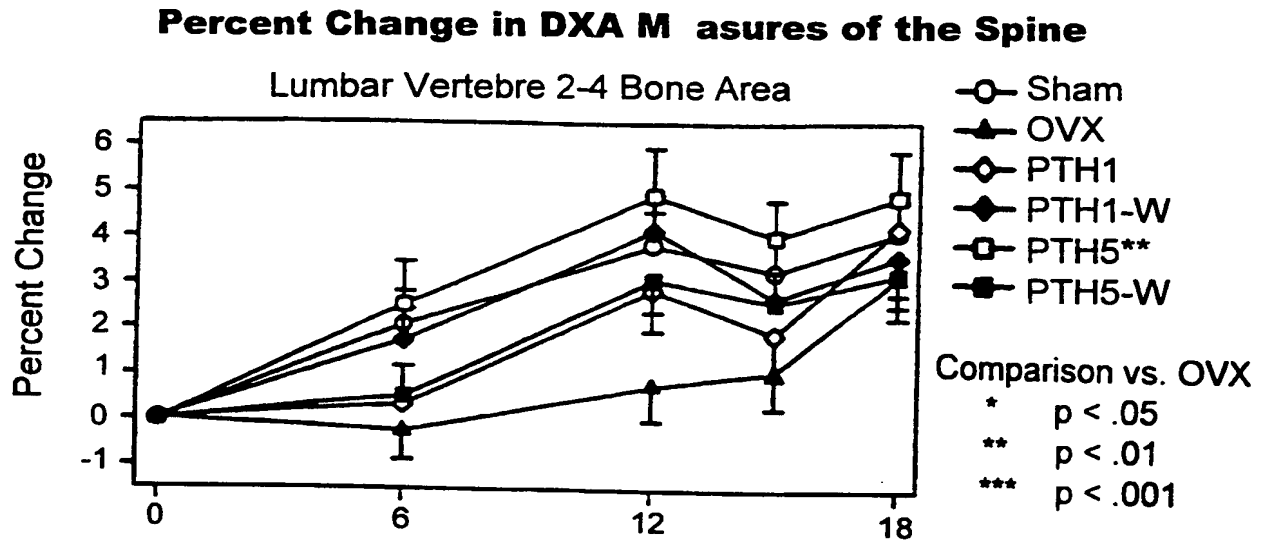 **FIG. 4B**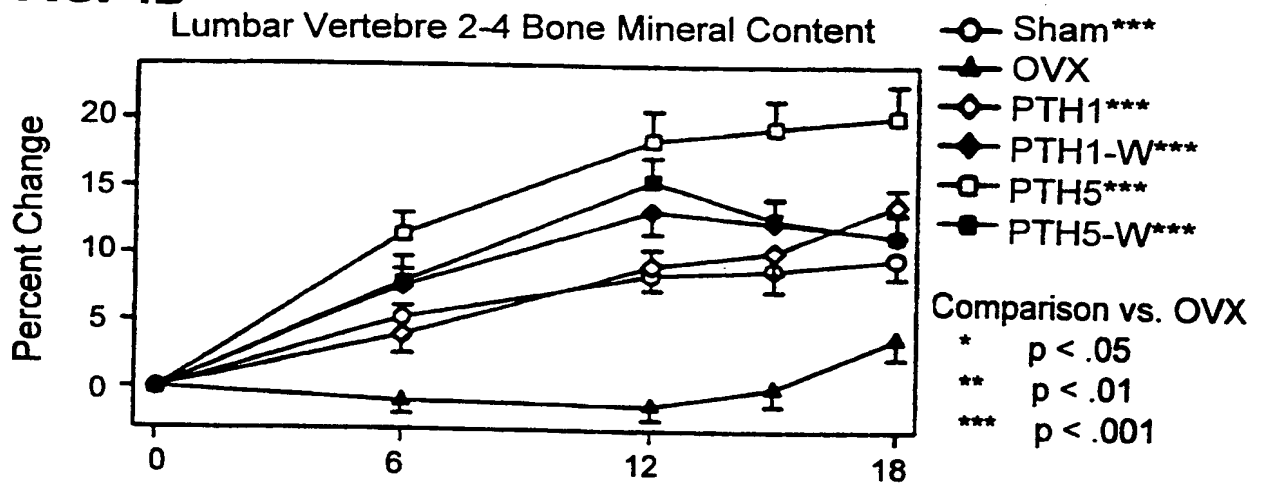 **FIG. 4C**

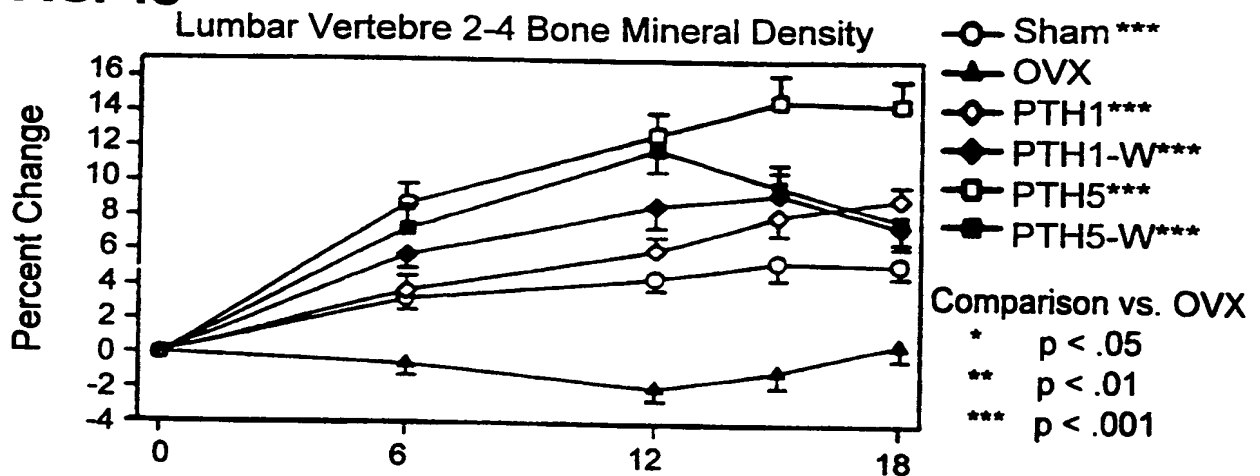

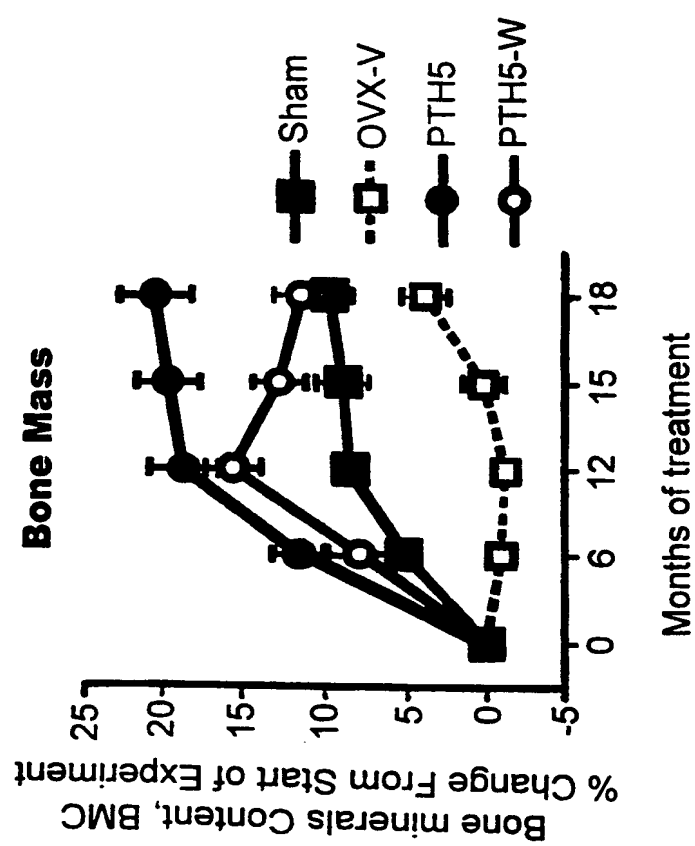

FIG.5A

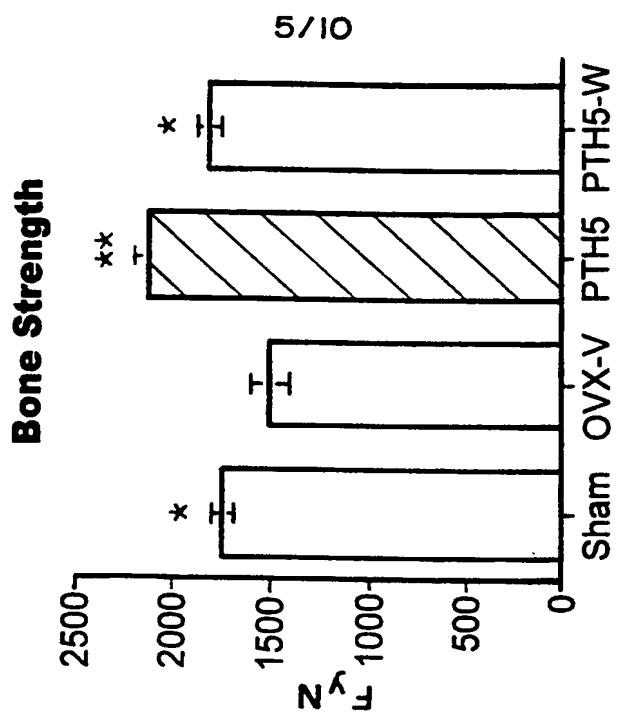

FIG. 5B

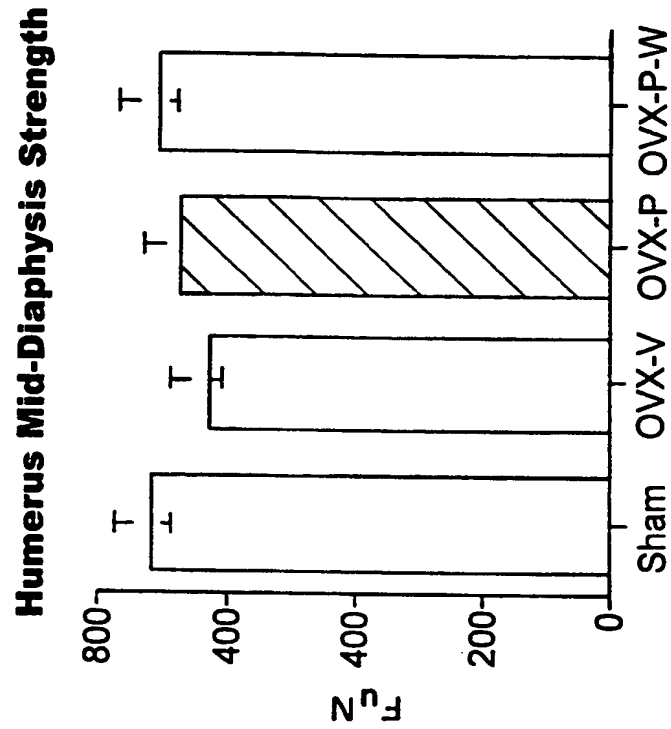

**FIG. 6B**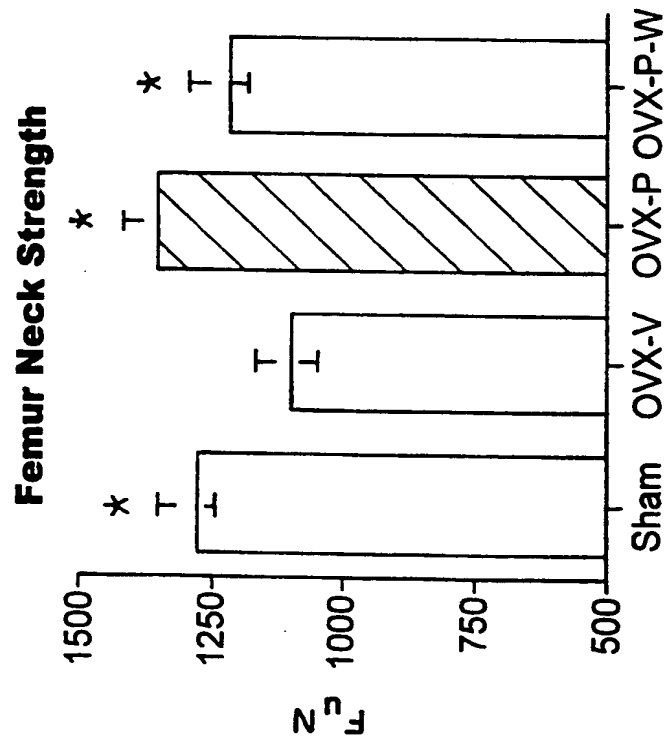 **FIG. 6A**

FIG. 7**Cortical bone surfaces formation: midshift humerus**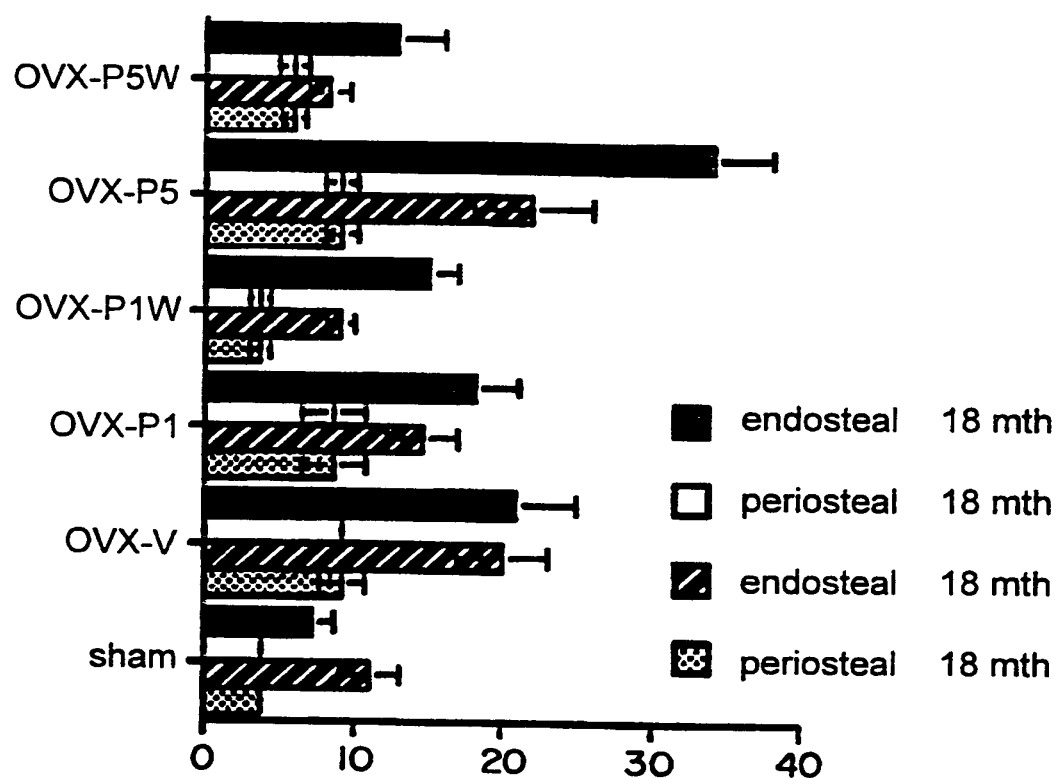 **Bone formation rate, BFR/BS**



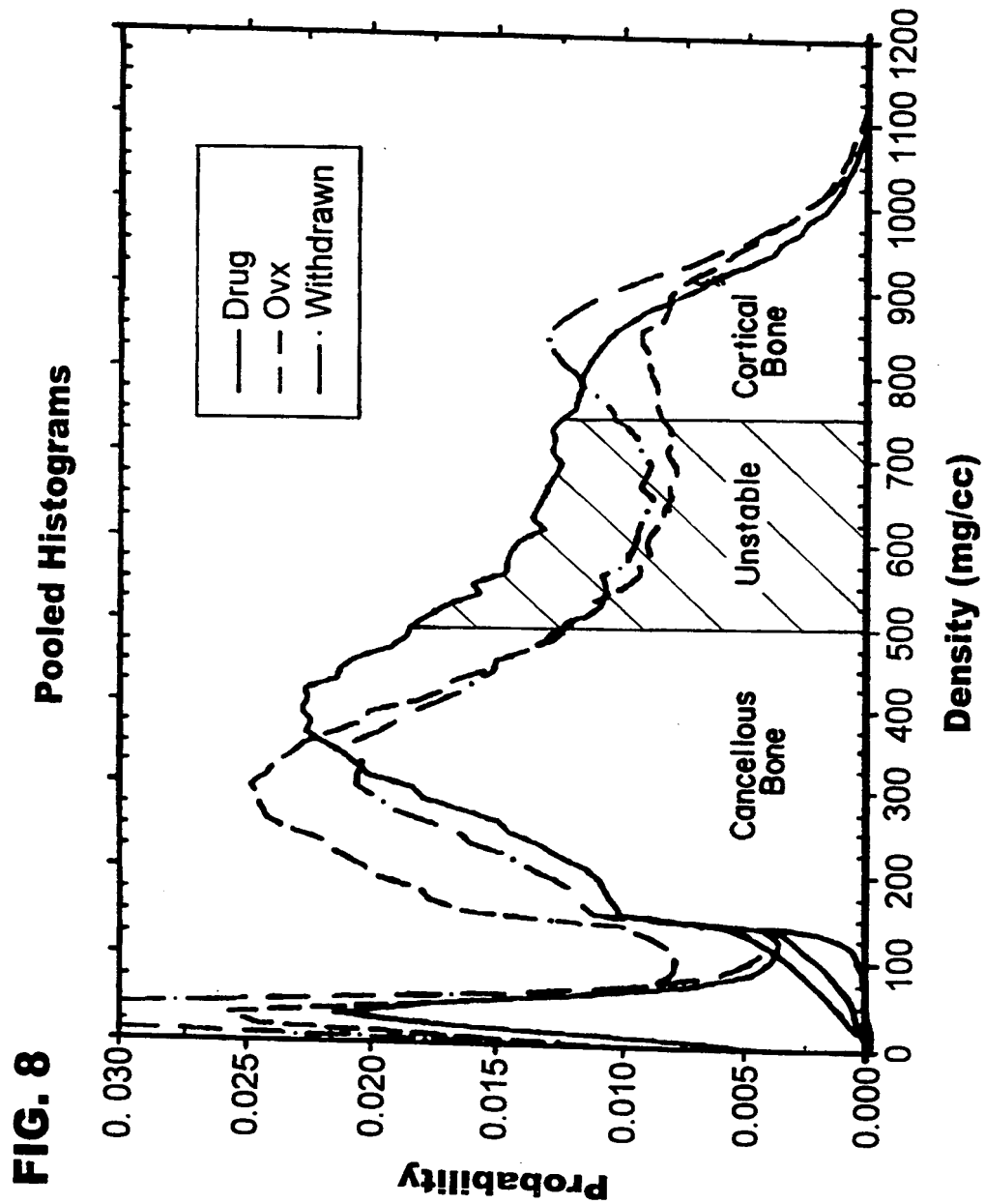

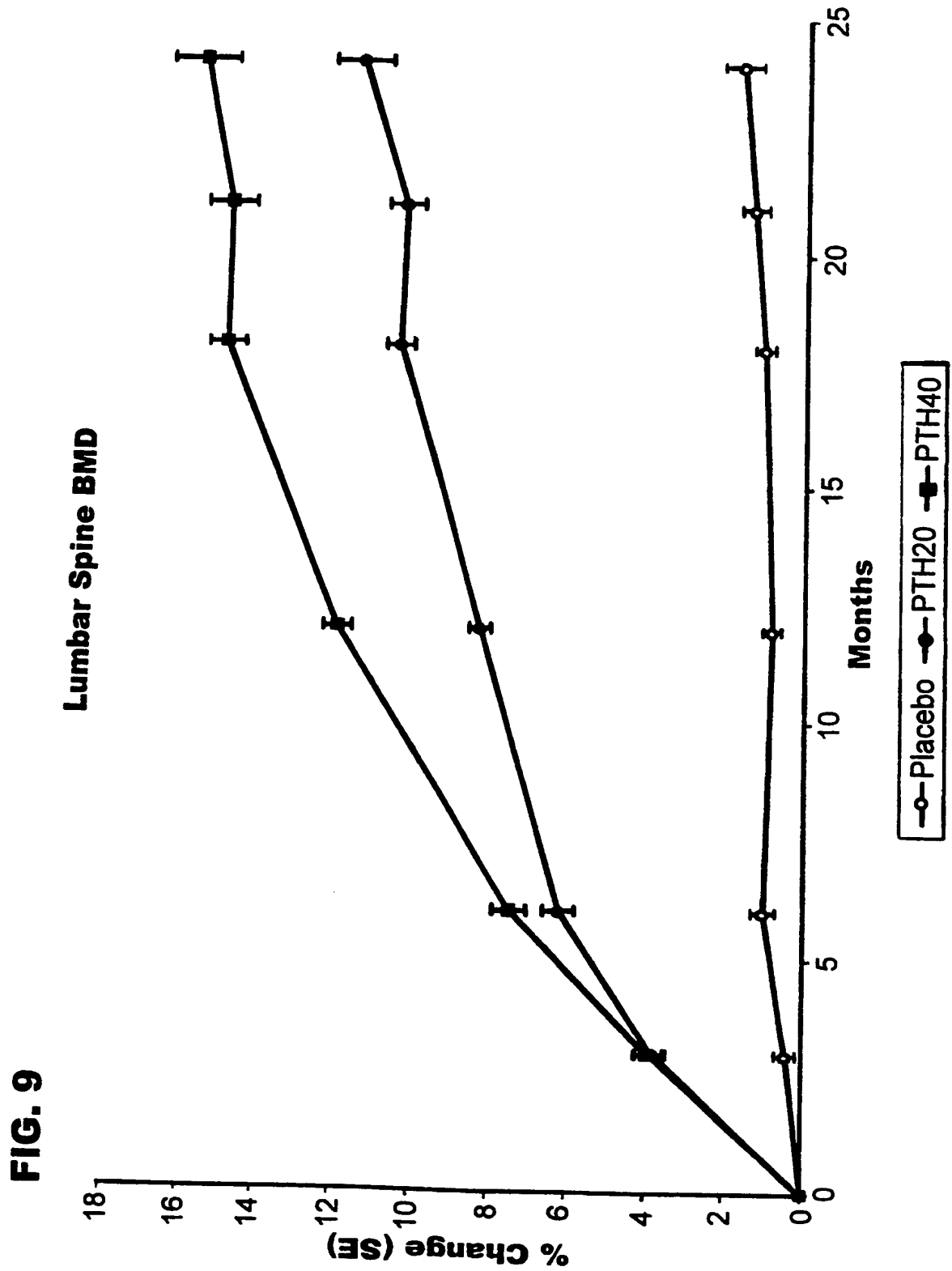

FIG.10

